









Atypical Fibroxanthoma with Granular Cell features

Pearls

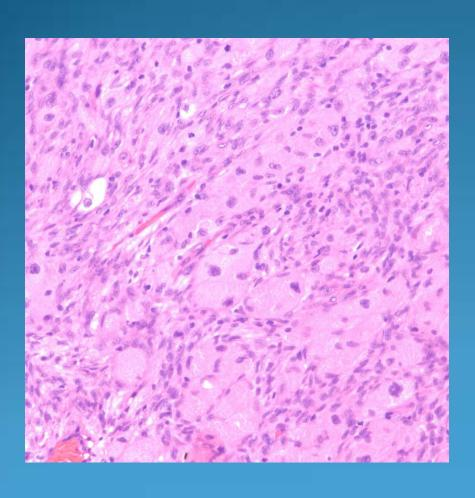

- Cytologically malignant spindle cells admixed with granular cells
- Rule out granular cell changes in carcinoma, sarcoma, and melanoma
- Need IHC: p63, CK, SMA, S100, HMB45, and MelanA